

# Fractures Radius et scaphoïde: Techniques chirurgicales en 2014



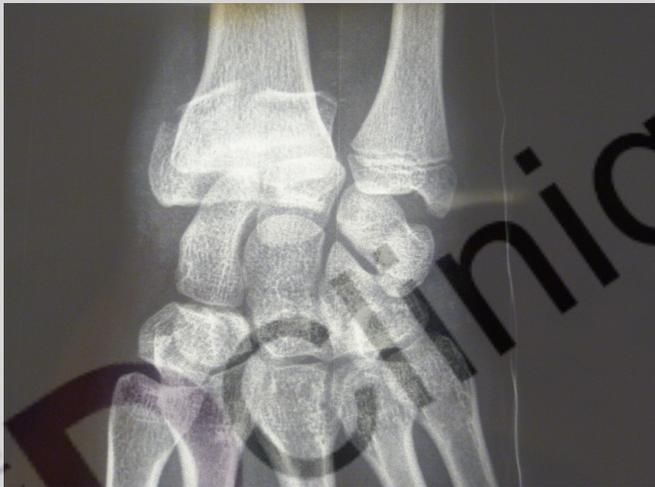

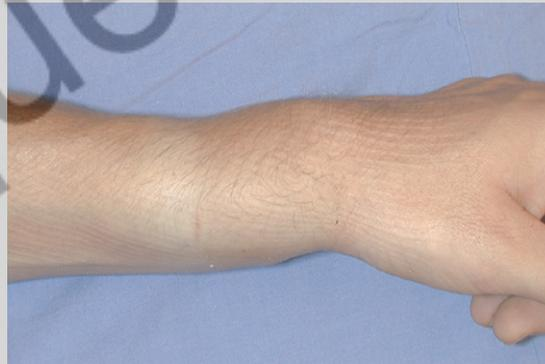

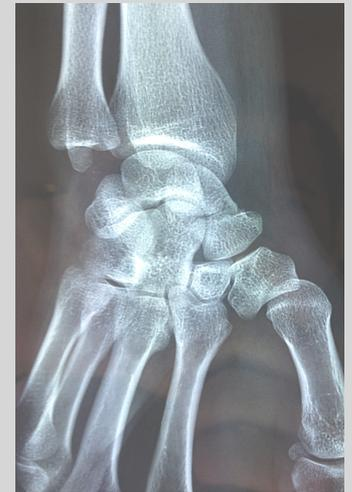

Dr Thomsen , *Clinique Drouot*

# Poignet



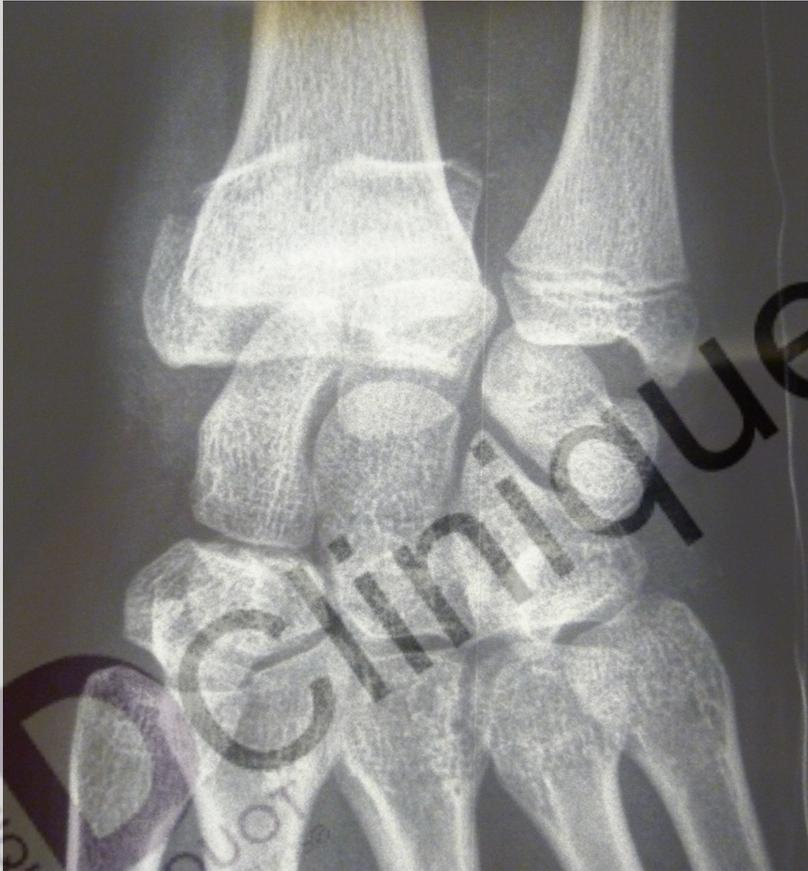

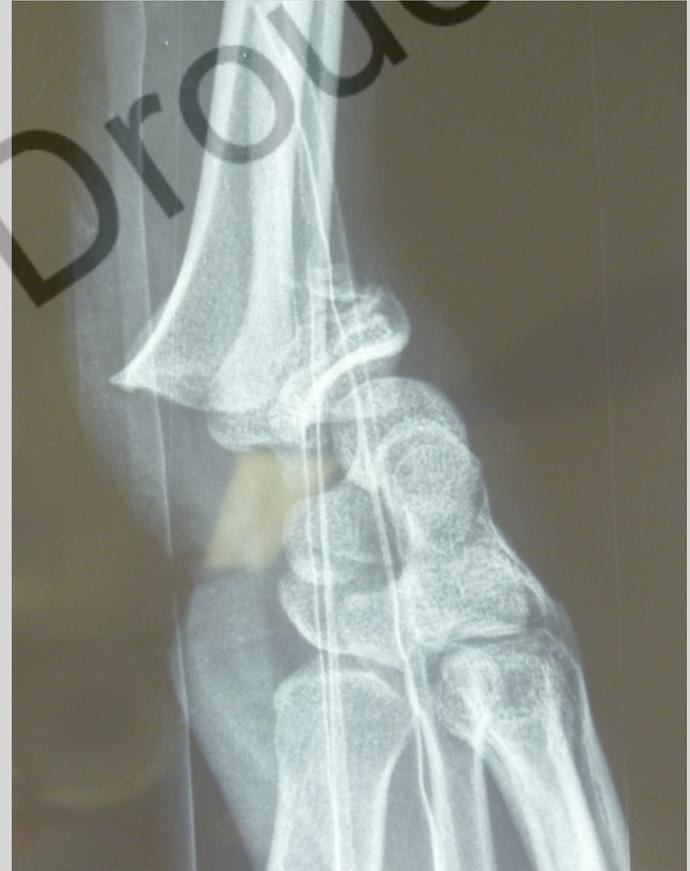

# Poignet



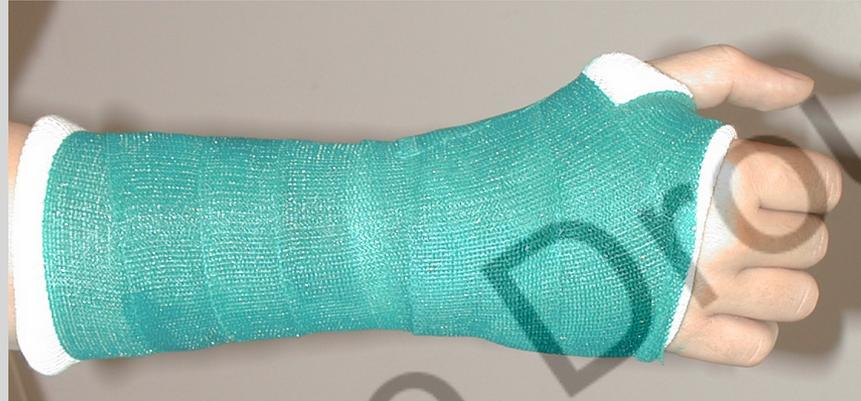

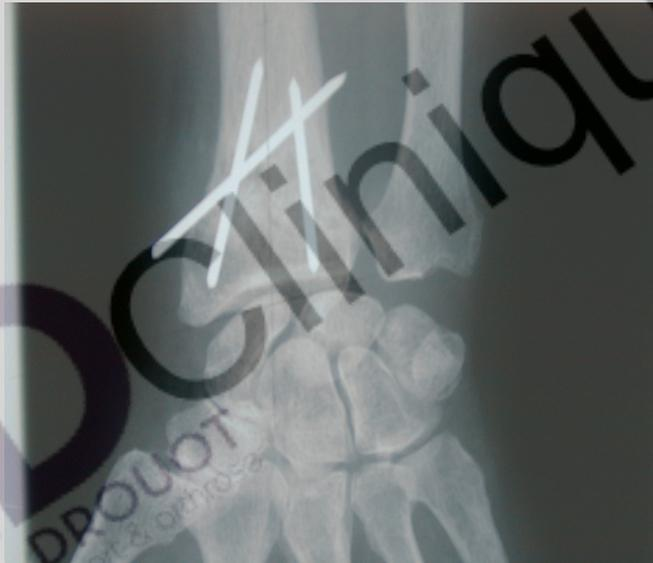

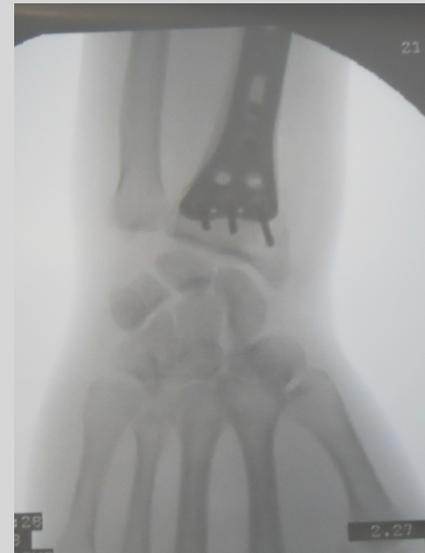

# Broches



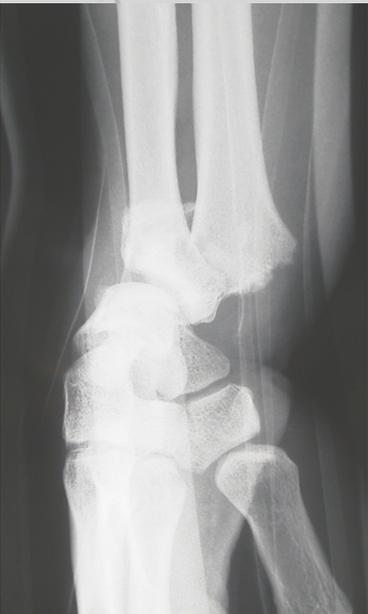

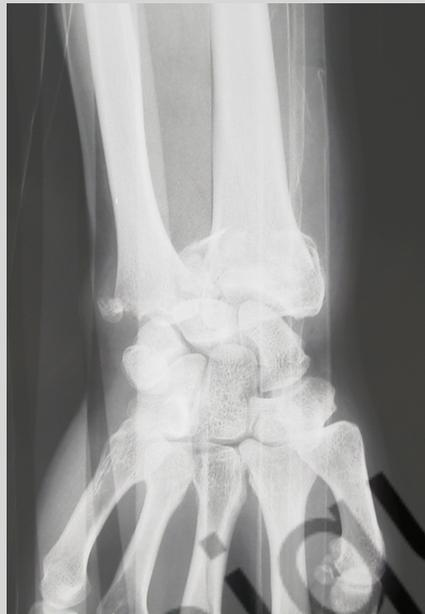

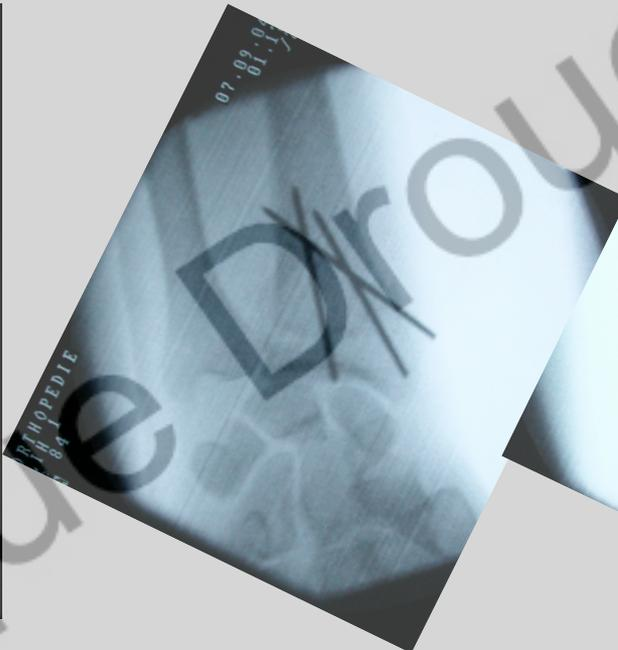

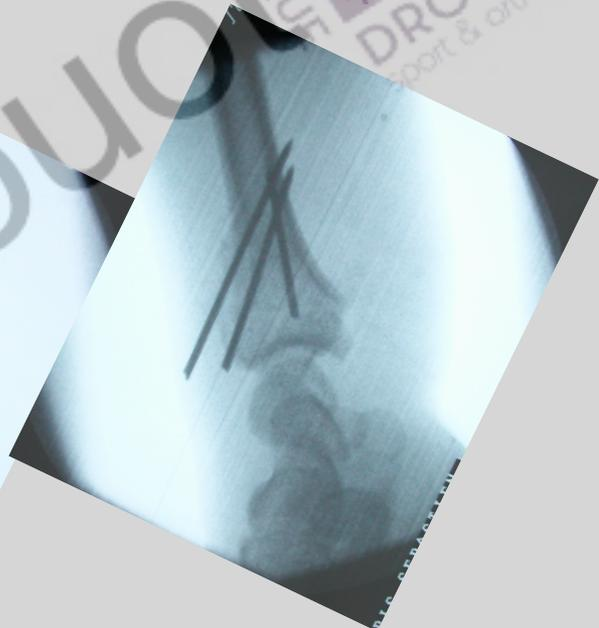

6 semaines



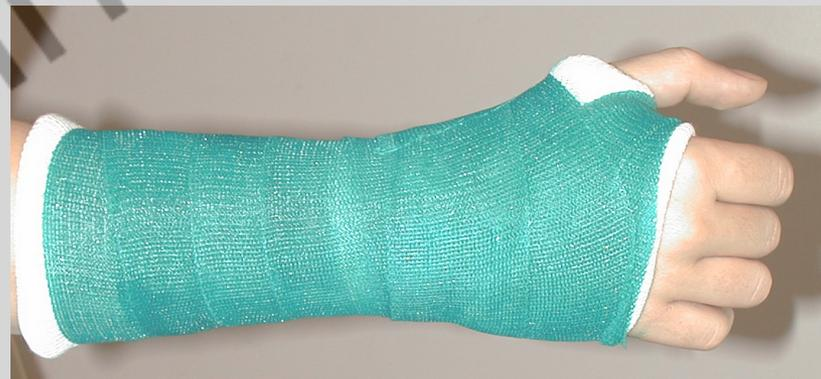

# Broches



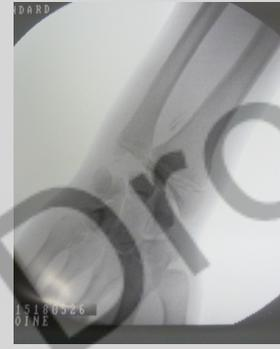

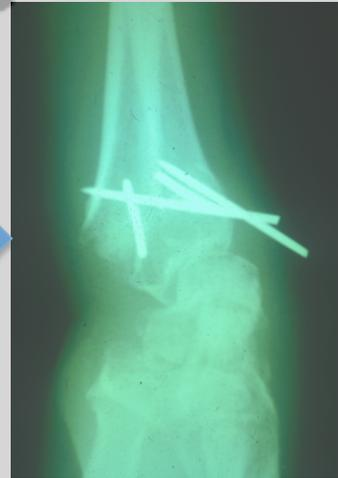

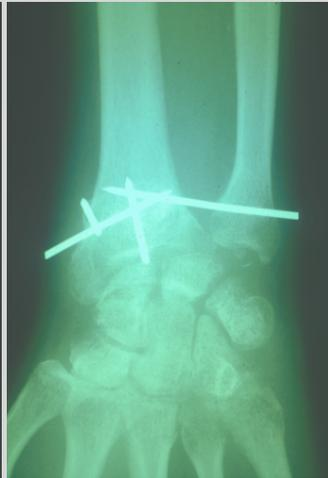

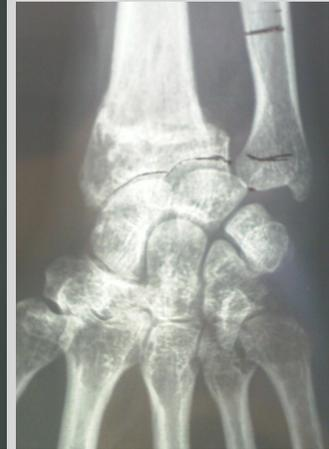

# Plaques verrouillées



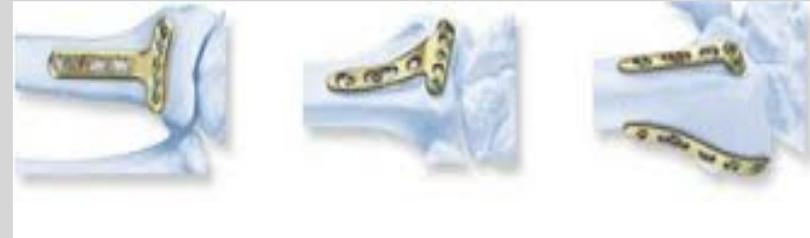

# Plaques verrouillées

# Poignet



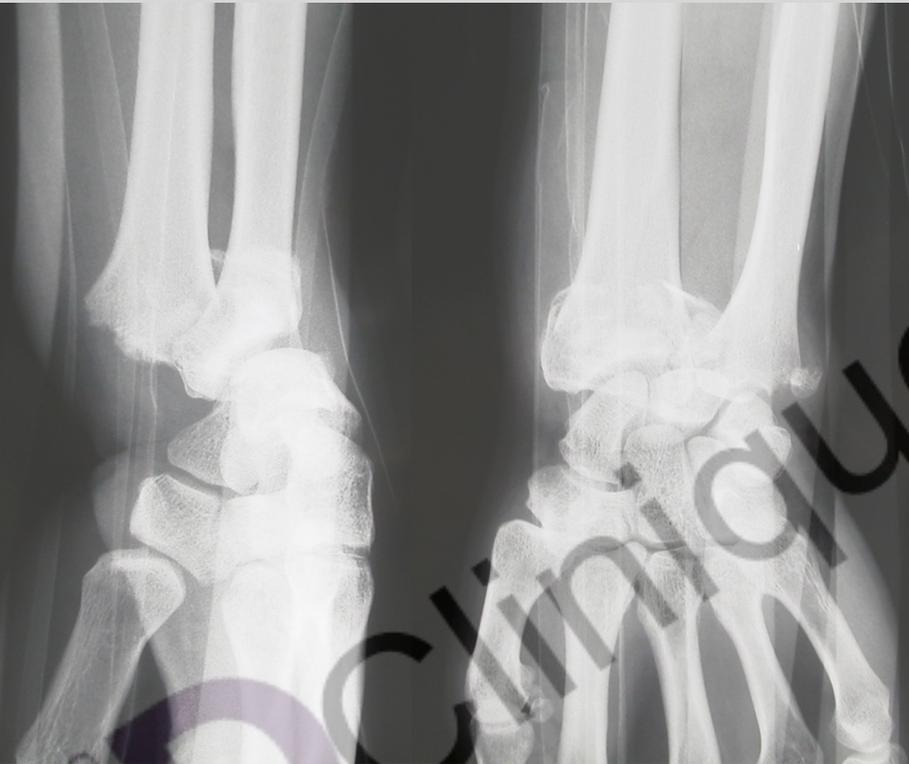

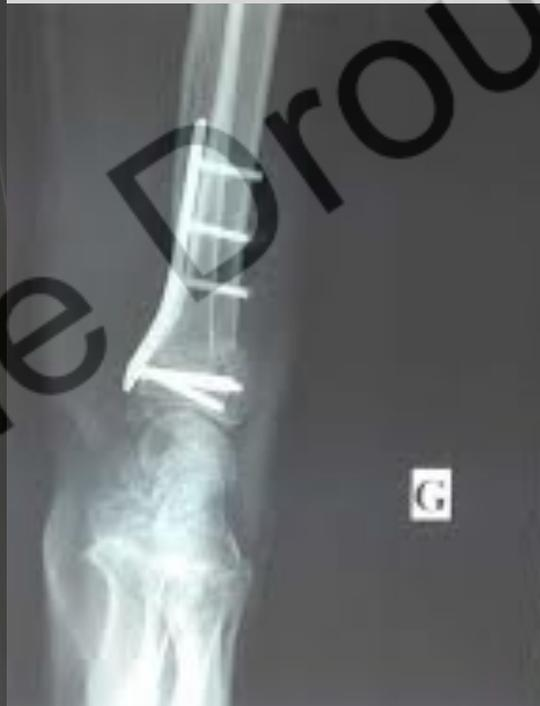

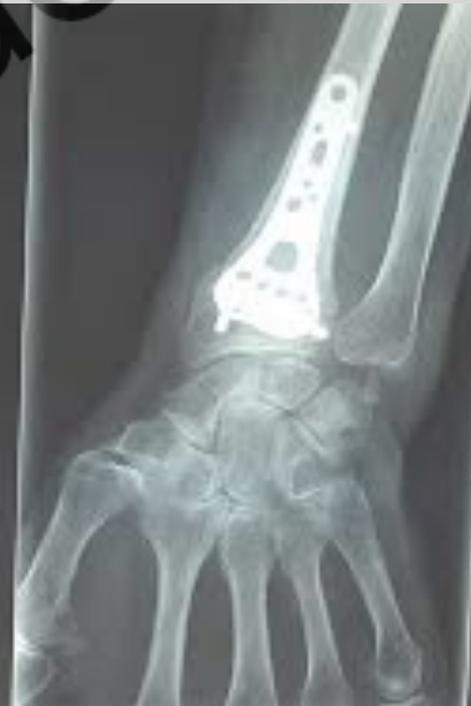

Réduction anatomique et stabilité

# Poignet



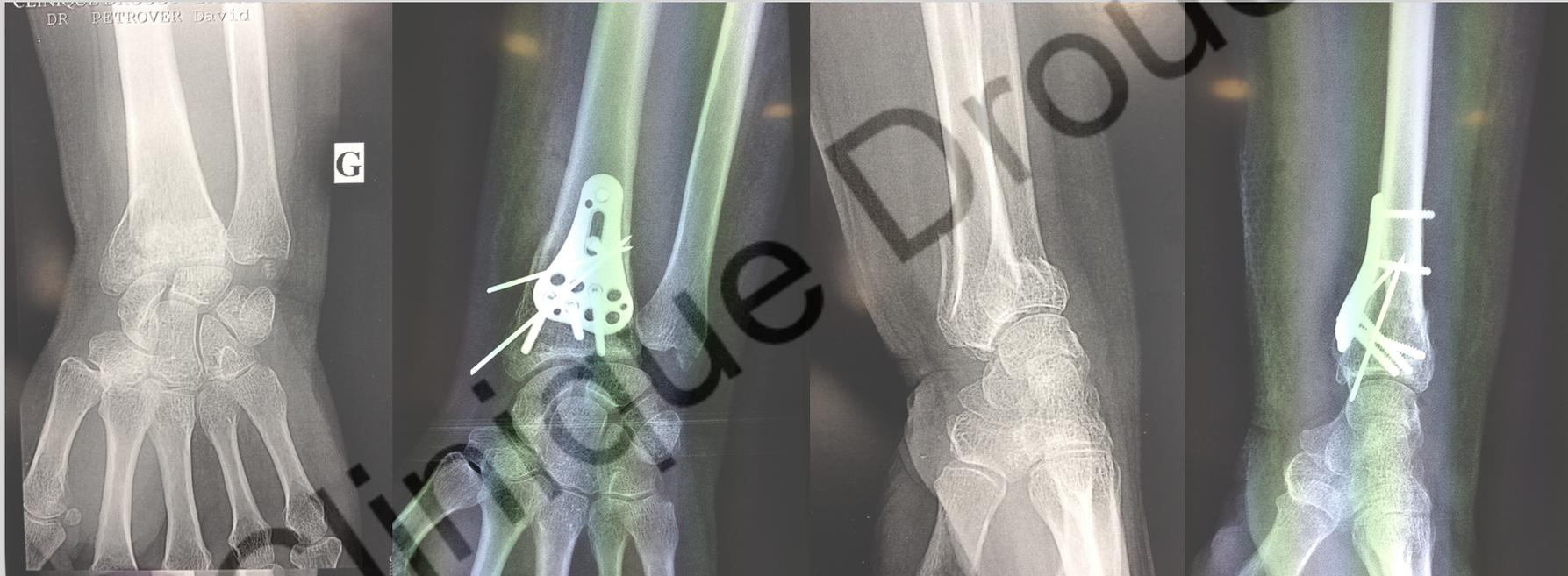

# Poignet



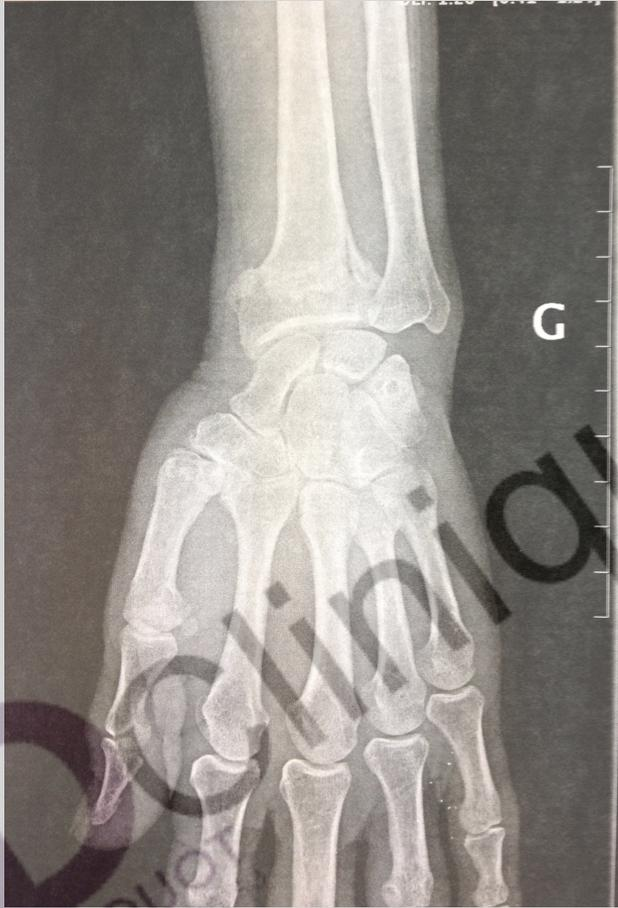

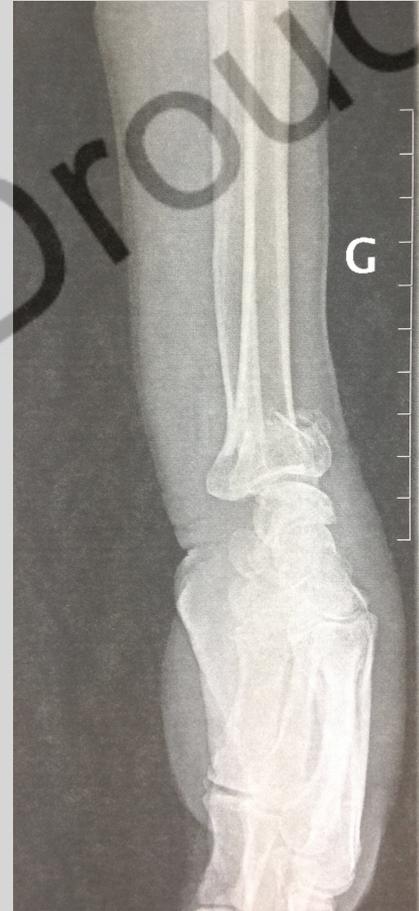

# Poignet



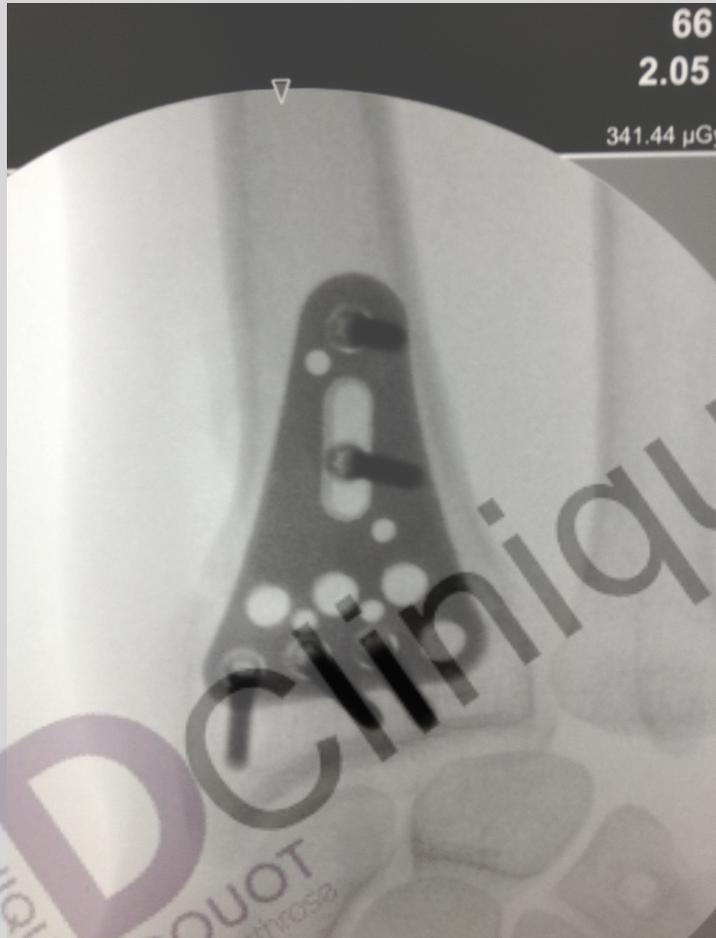

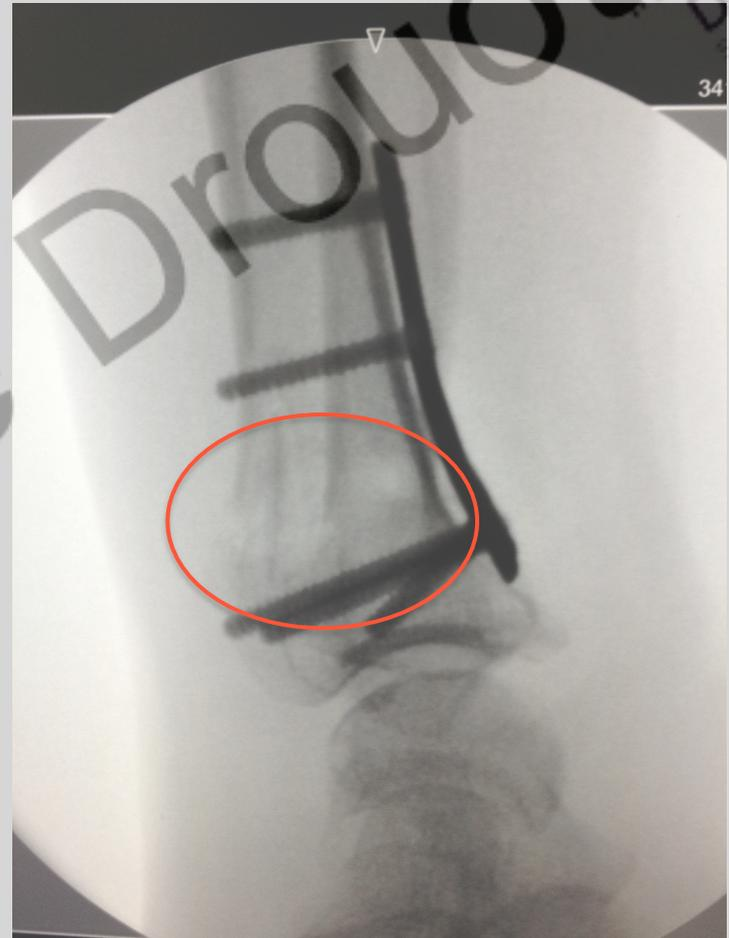

# Poignet



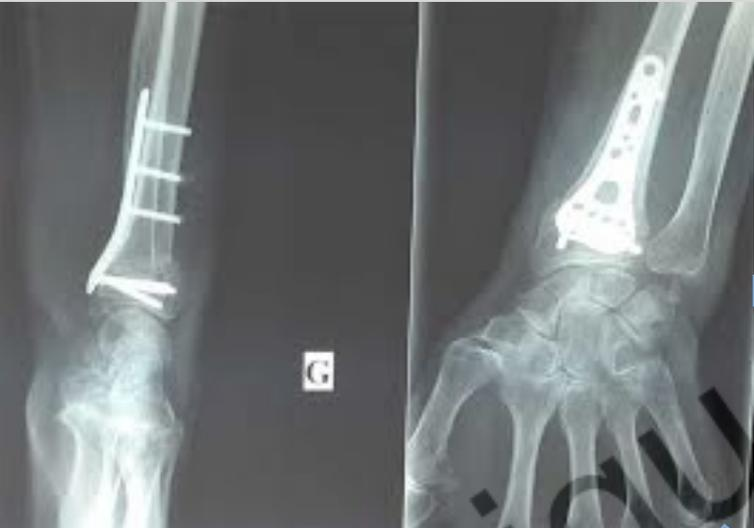

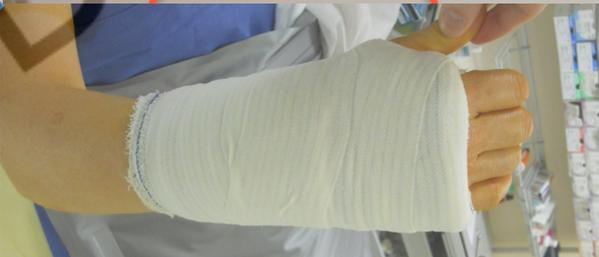

10 jours

Précocement

Précocement



Pas de rééducation

Autonomie

# Scaphoïde

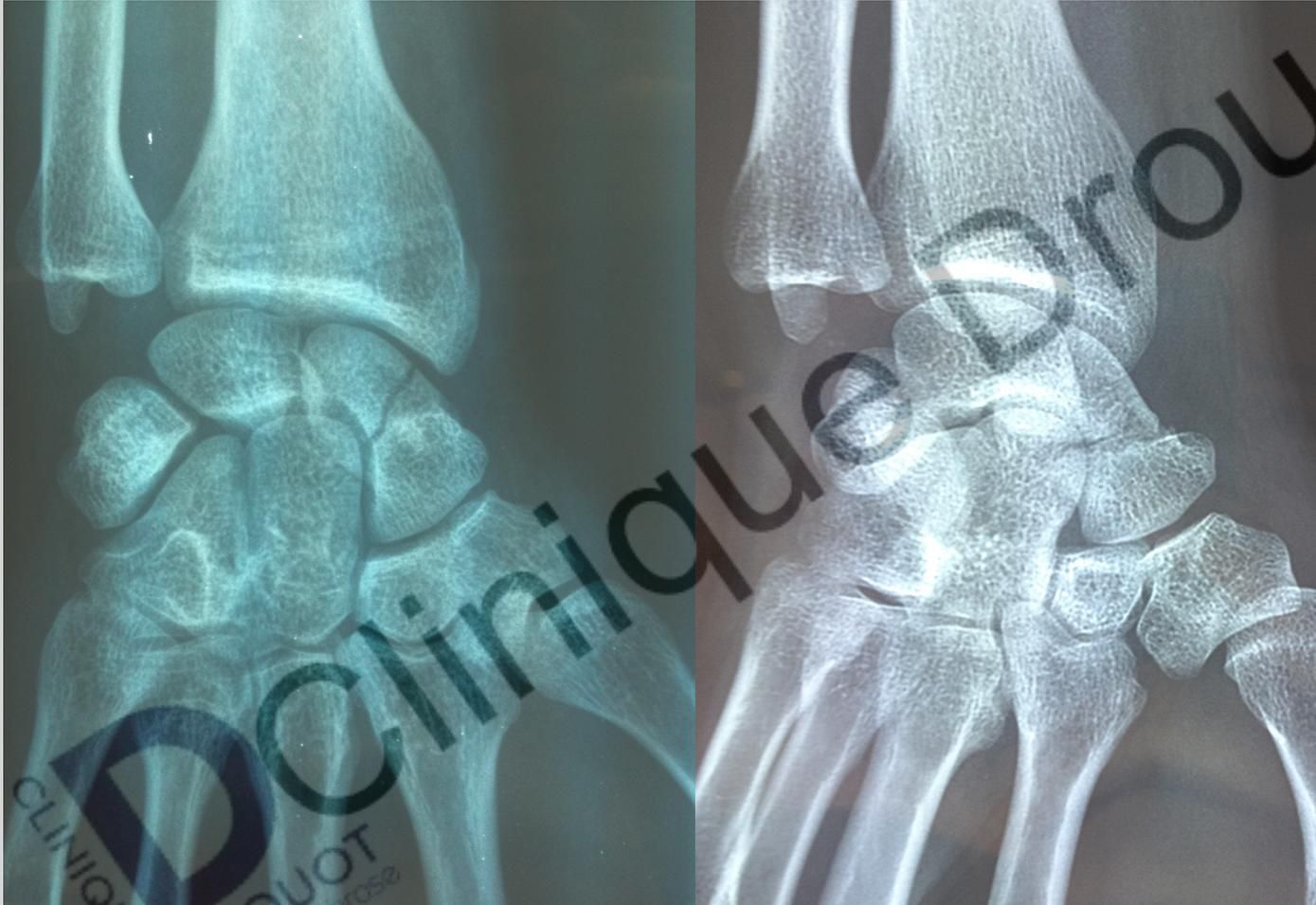

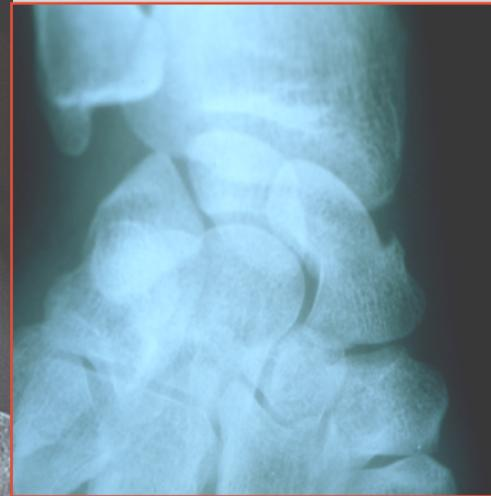

# Scaphoïde: Traitement orthopédique



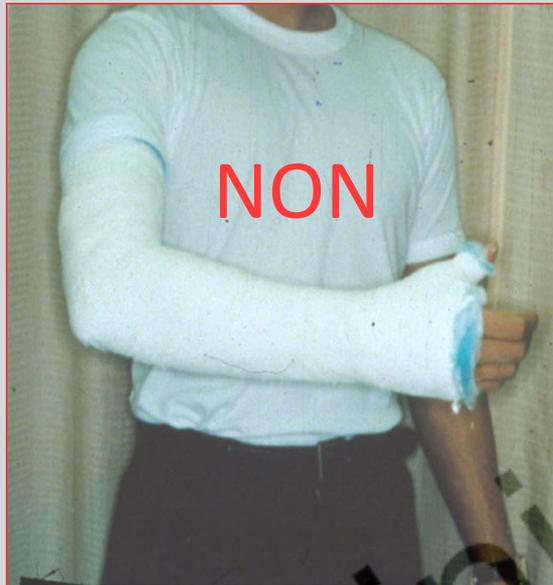

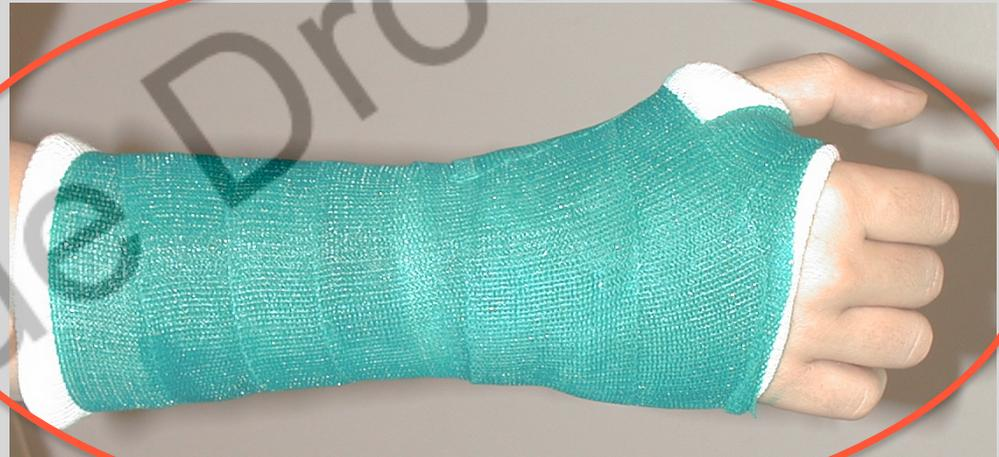

3 mois

# Scaphoïde: Traitement chirurgical



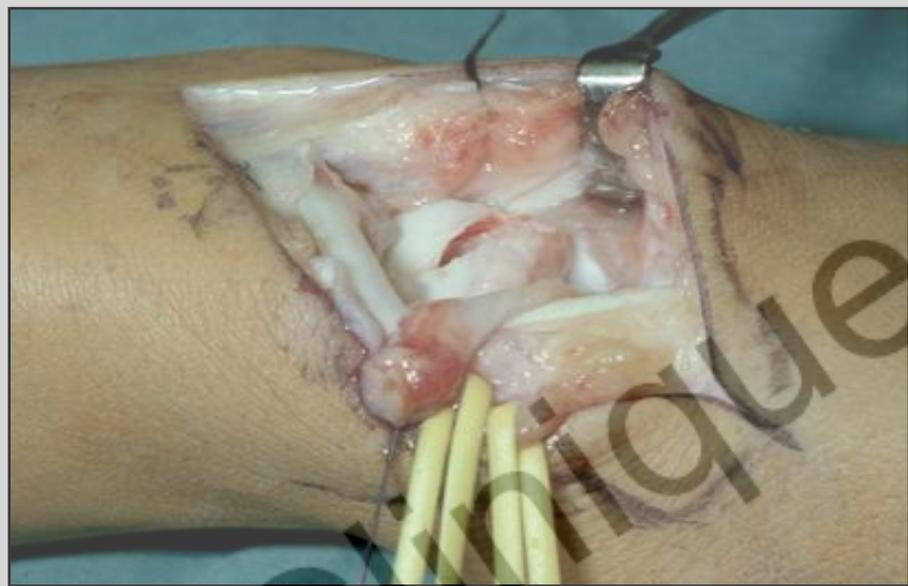

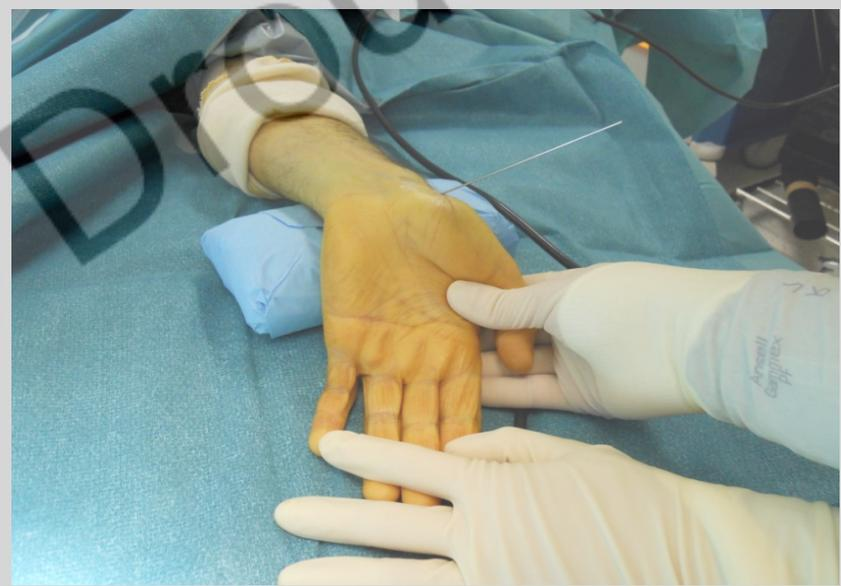

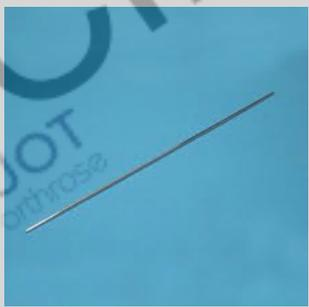

# Vis à compression



# Scaphoïde : Vissage percutanée



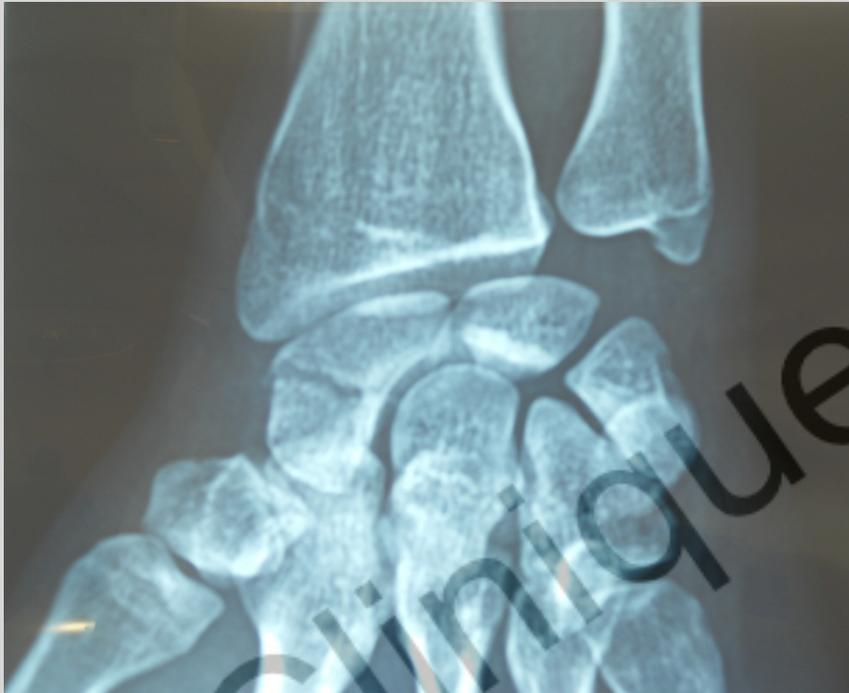

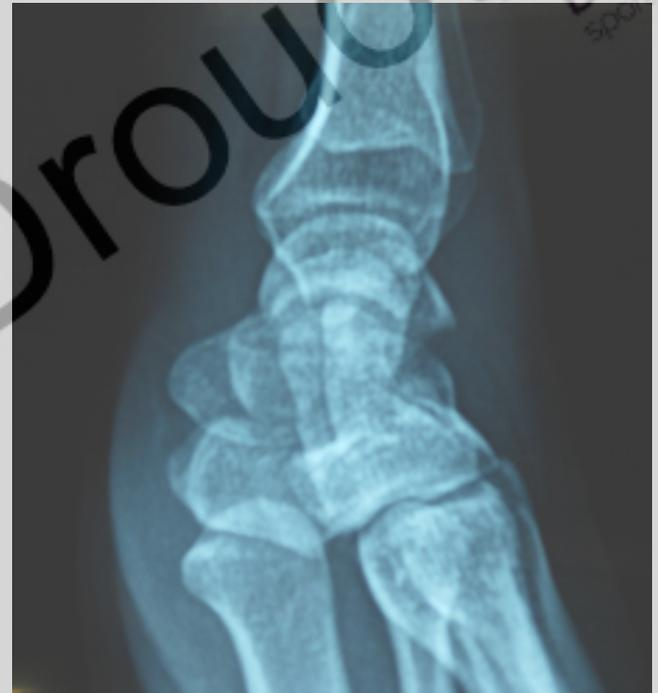

# Scaphoïde : Vissage percutané



a



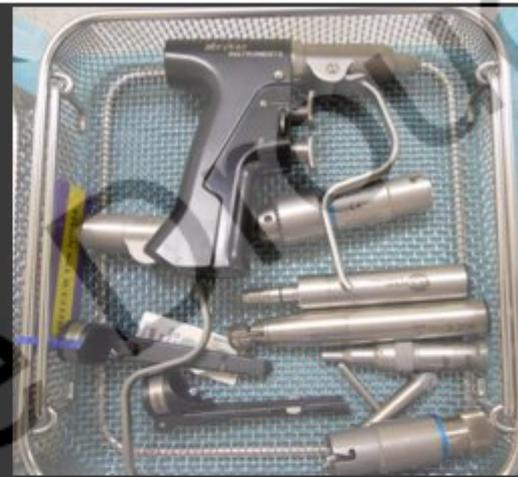

b



c



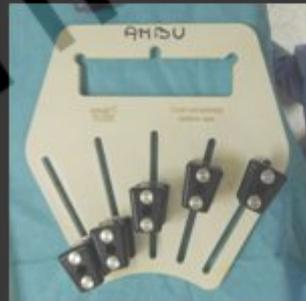

d



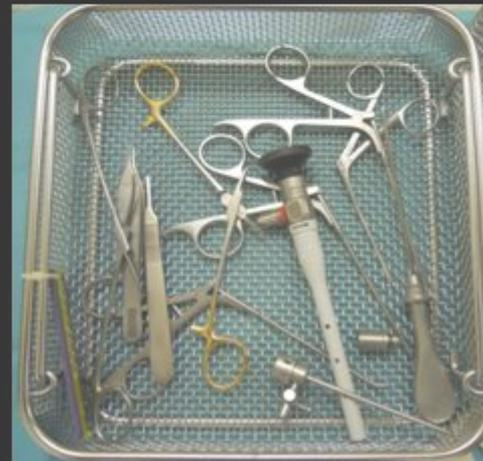

e



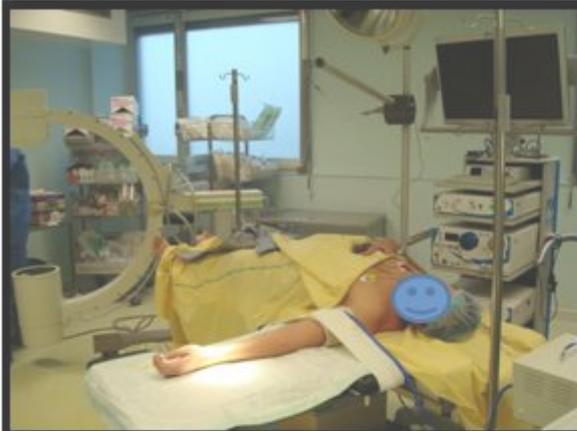

a

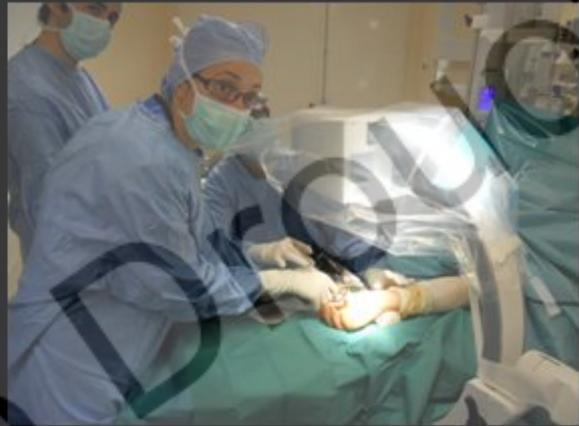

b

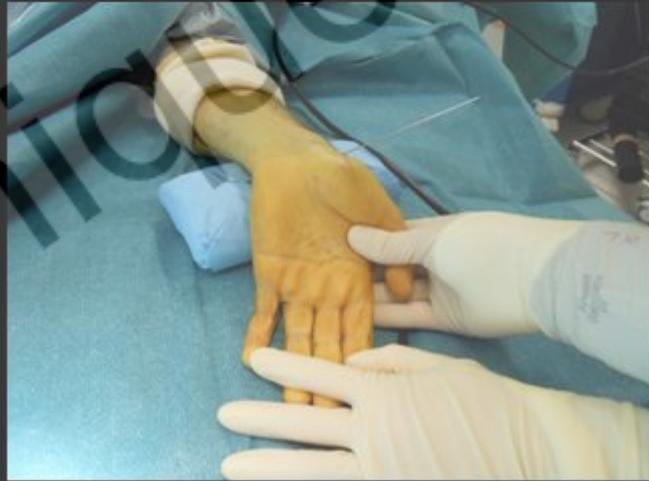

c

# Scaphoïde : Vissage percutané



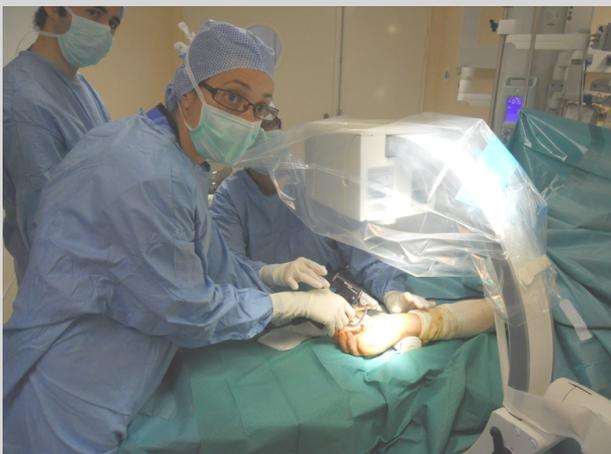

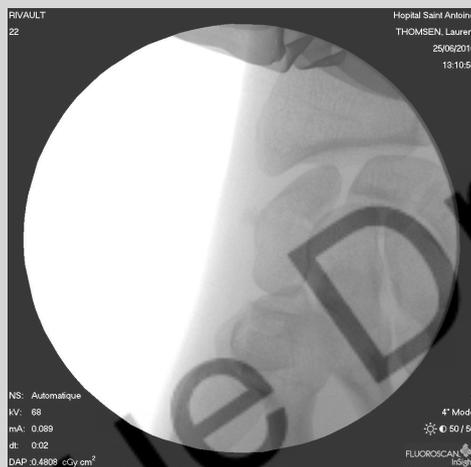

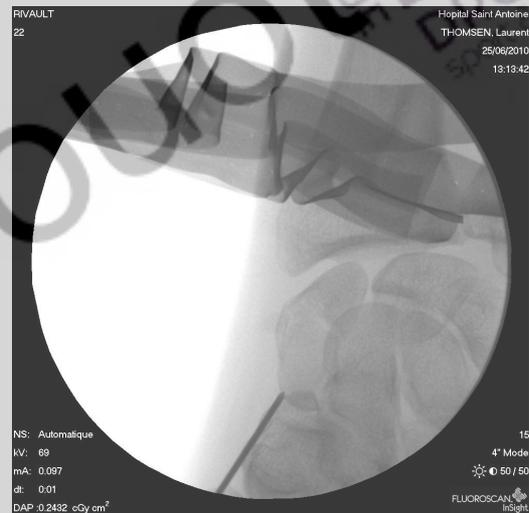

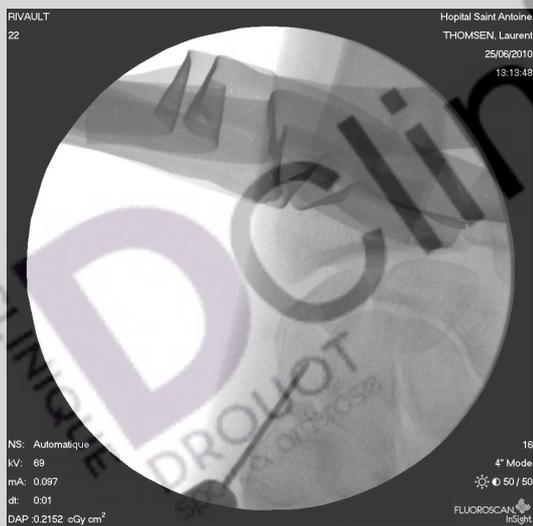

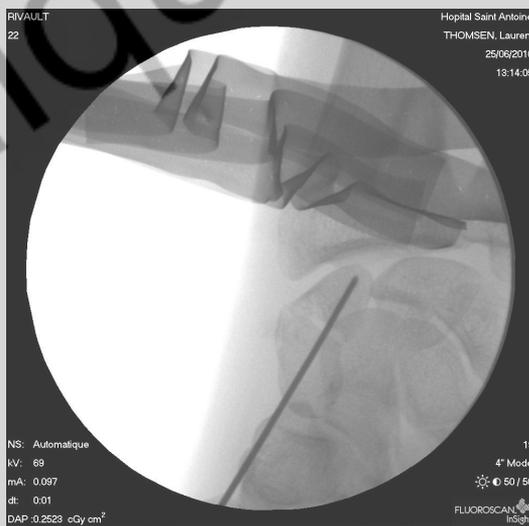

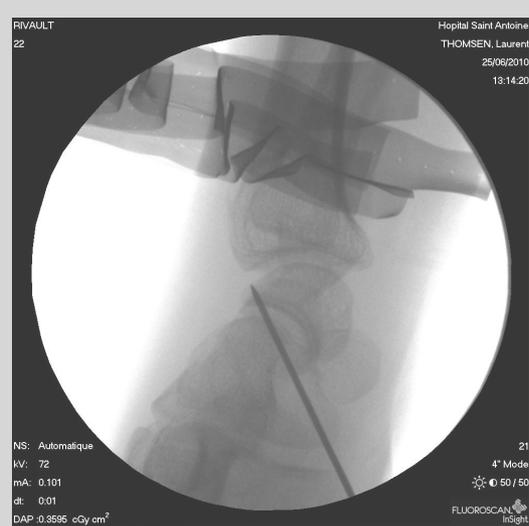

# Scaphoïde : Vissage percutané



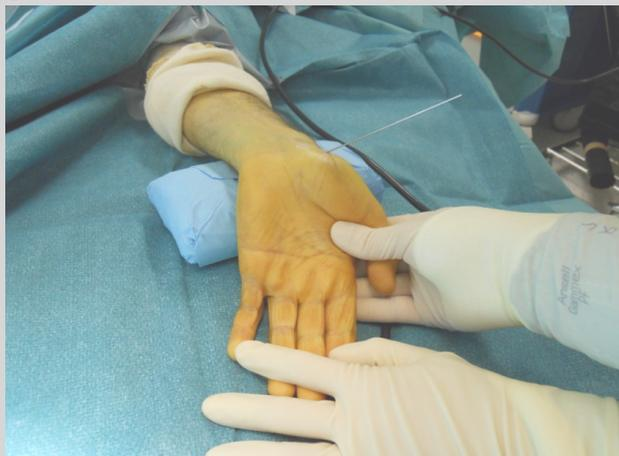

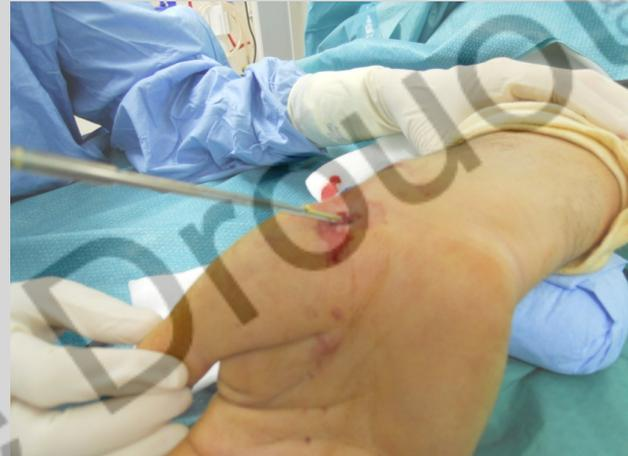

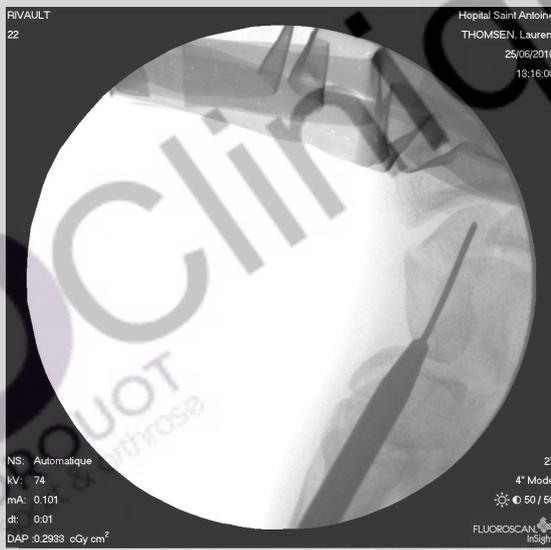

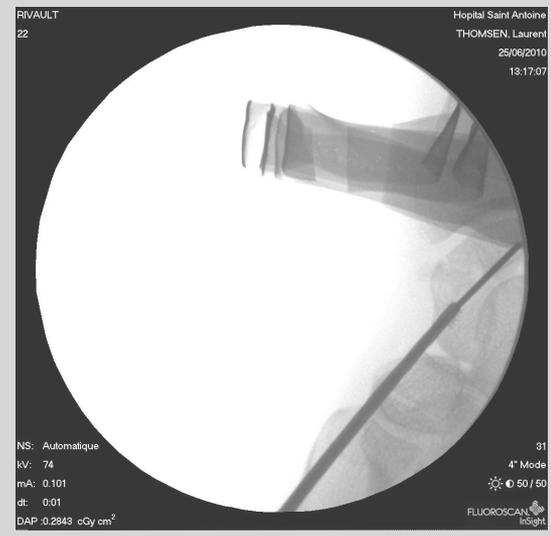

# Scaphoïde : Vissage percutanée



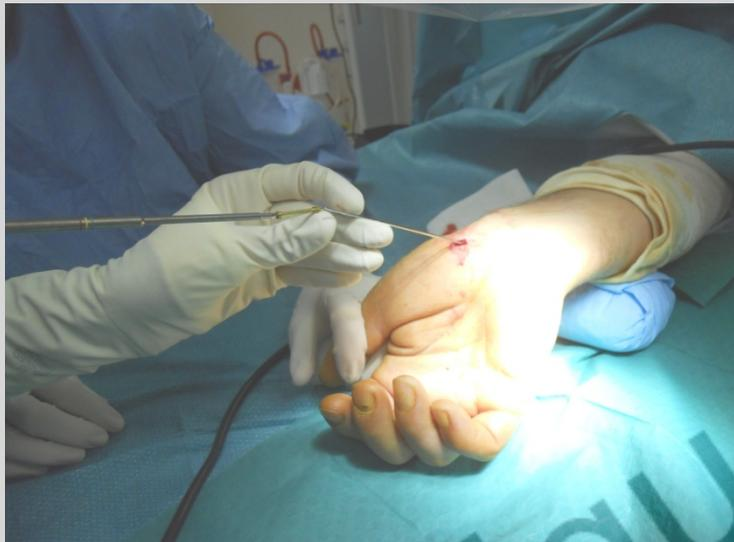

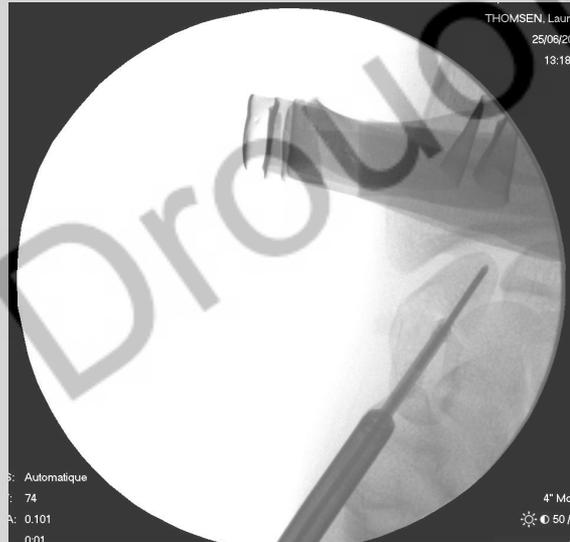

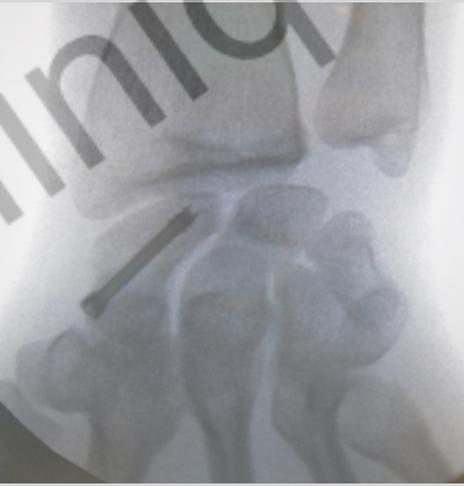

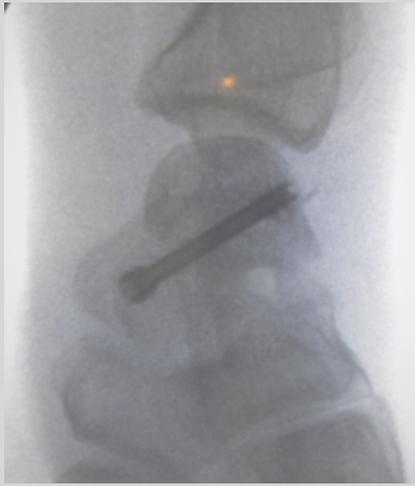

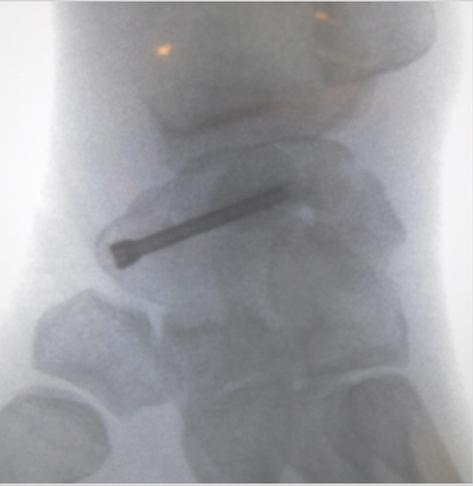

# Scaphoïde : Vissage percutané



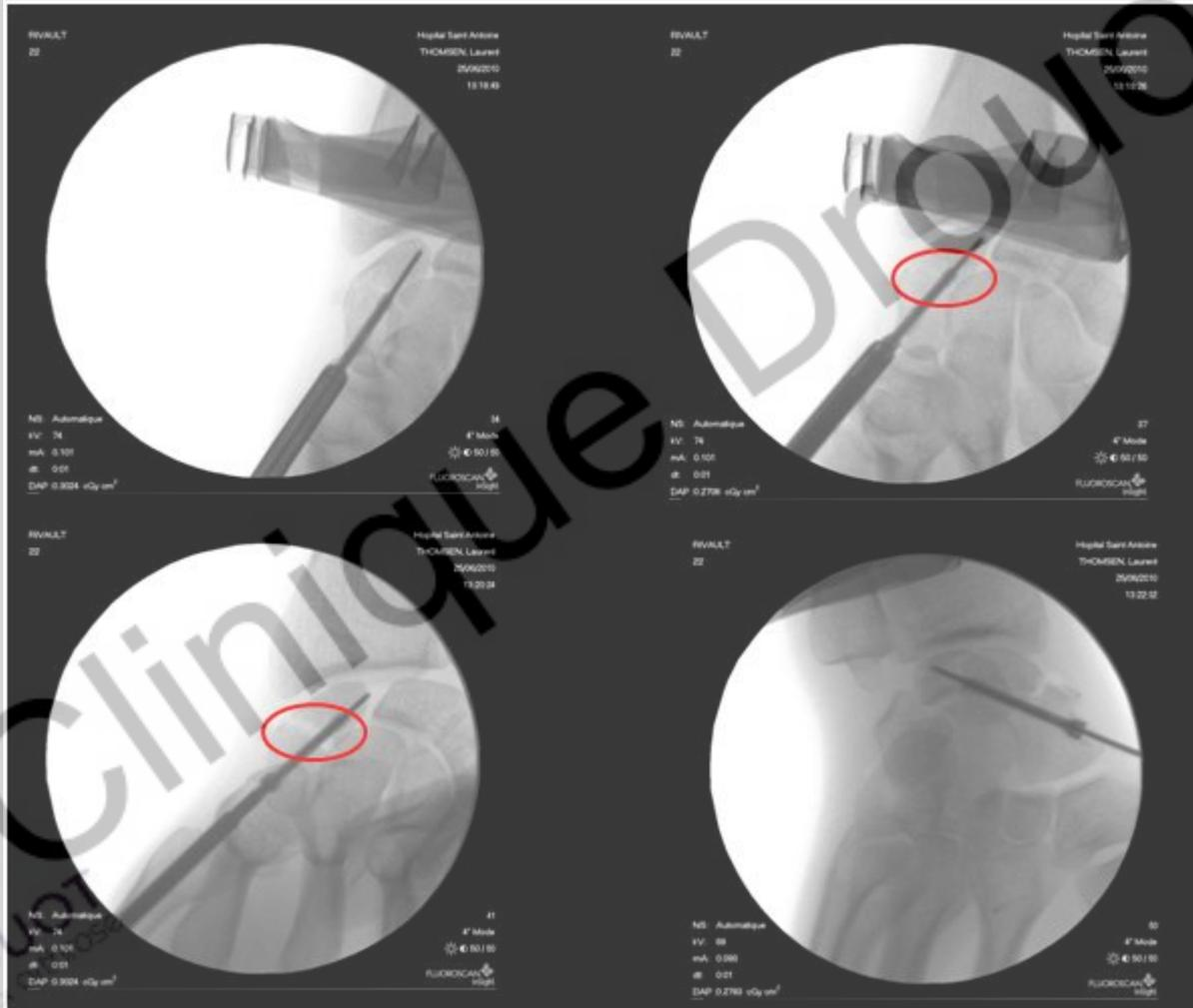

# Scaphoïde : Vissage percutané



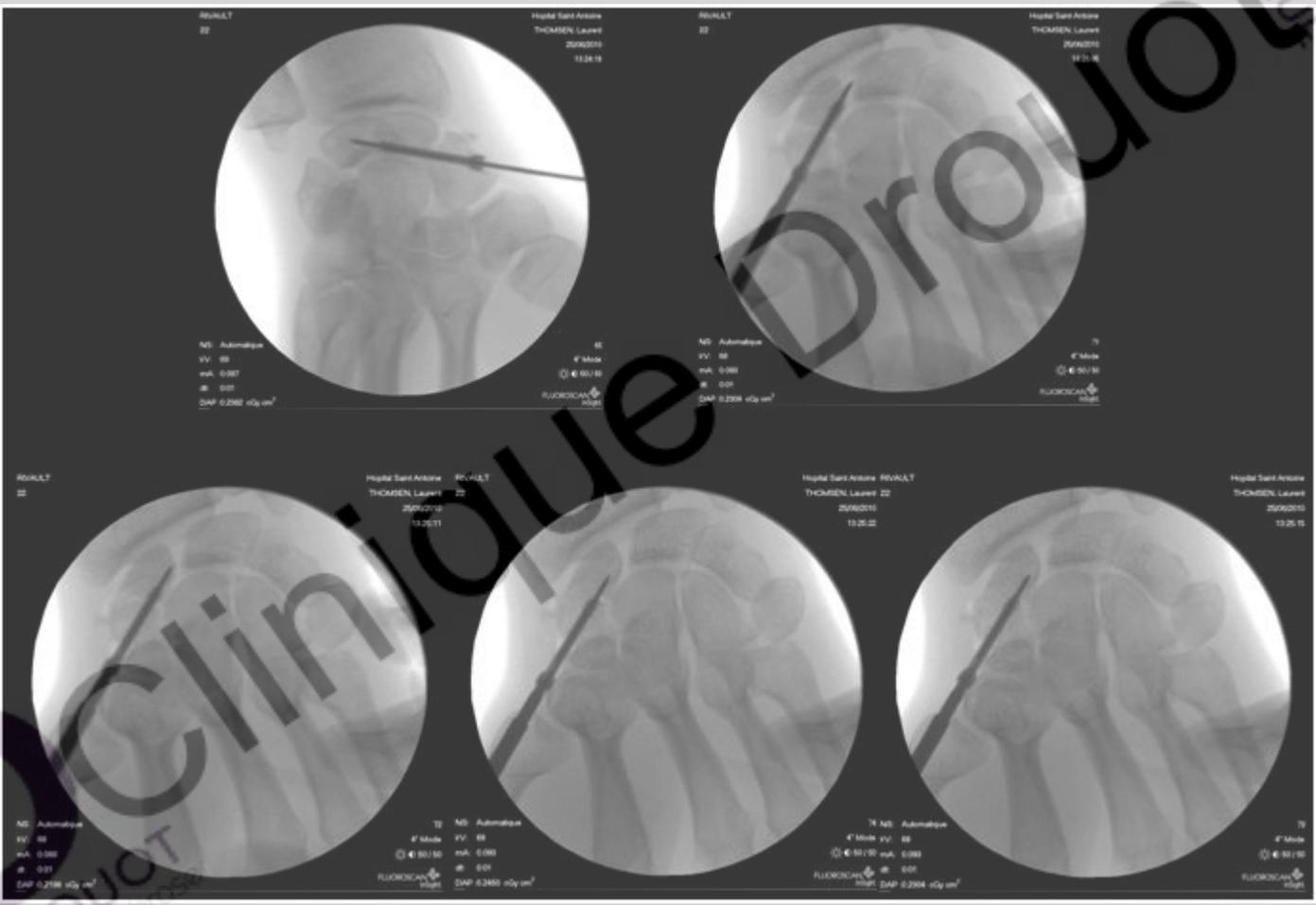

# Scaphoïde : Vissage percutané



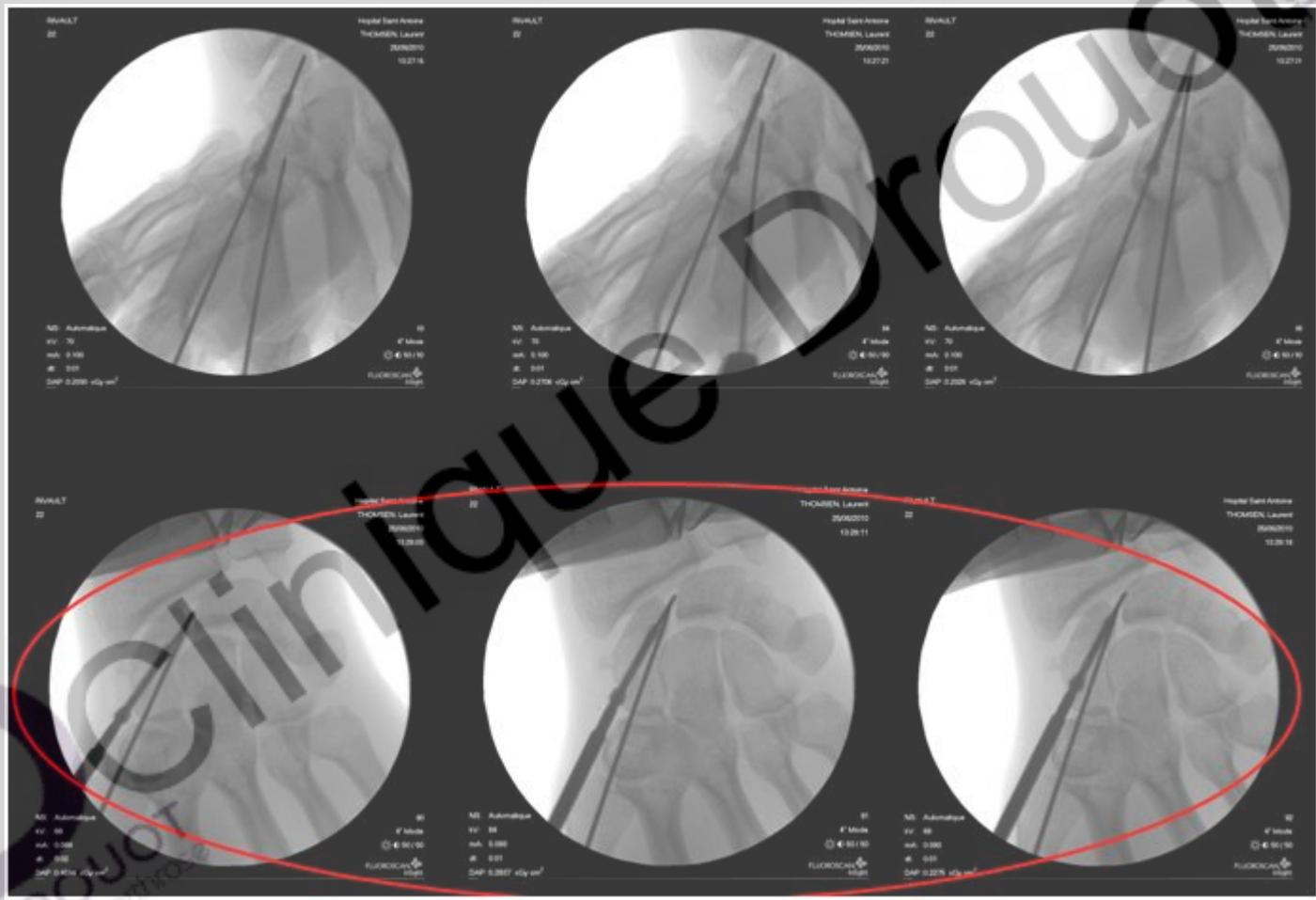

# Scaphoïde : Vissage percutané



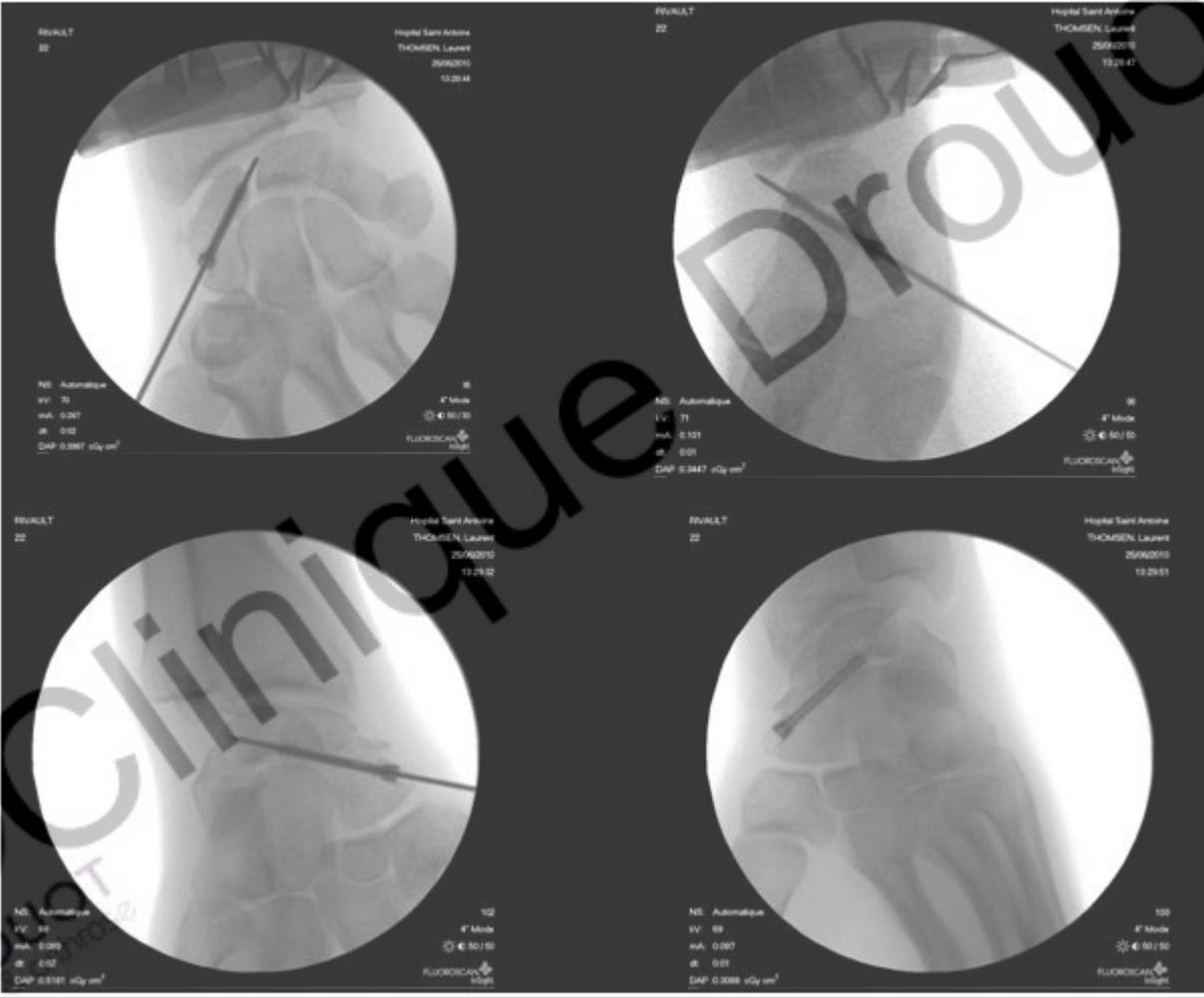

CLINIQUE

D

DROUOT  
sport & arthrose



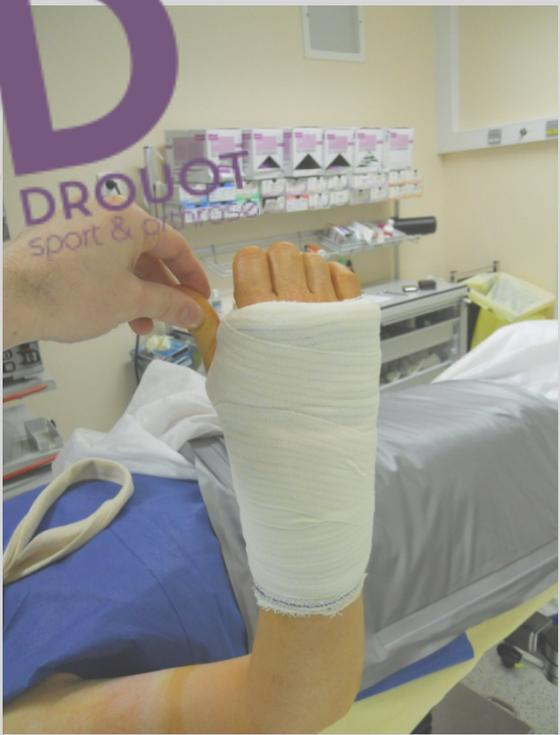

CLINIQUE

D

DROUOT  
sport & arthrose



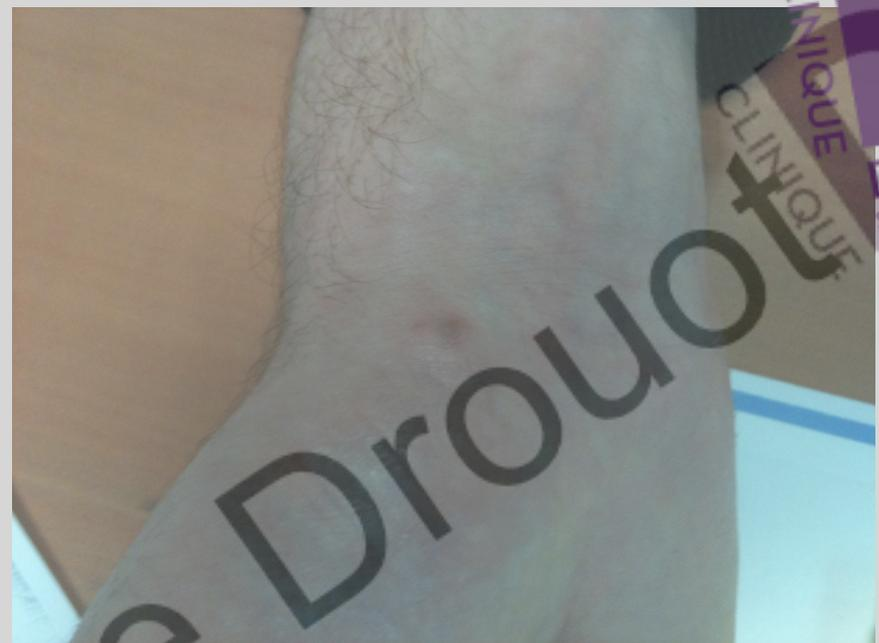

# Vissage percutané/ Arthroscopie?



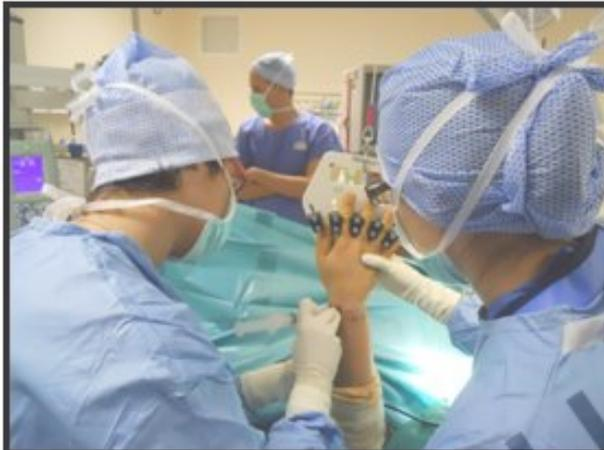

a



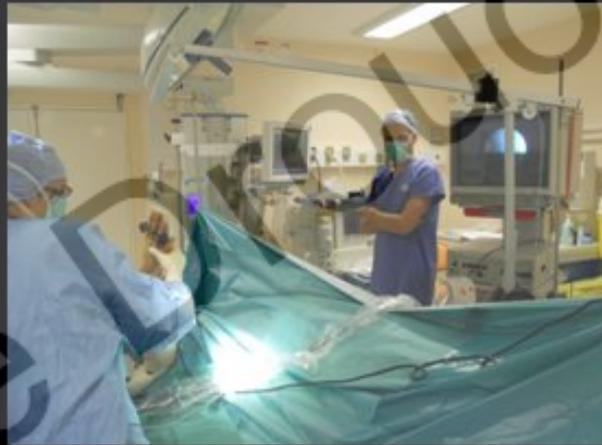

b

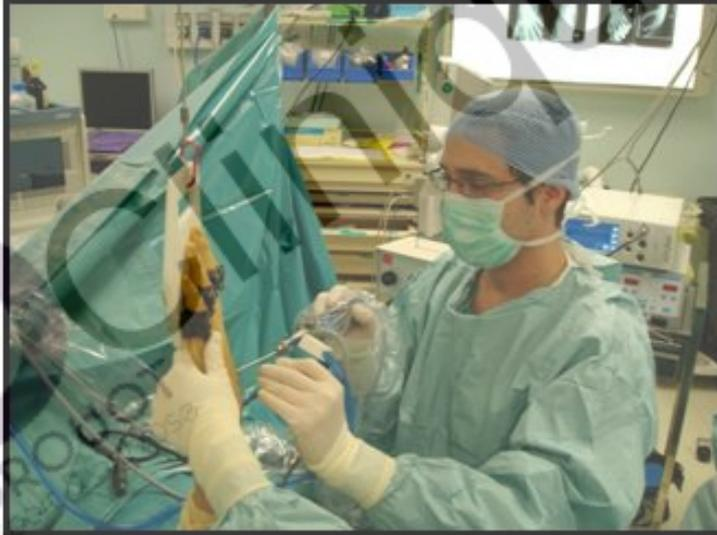

c

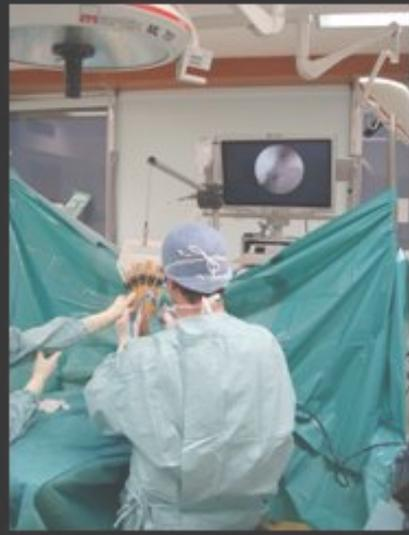

d

# Vissage percutanée/ Arthroscopie?



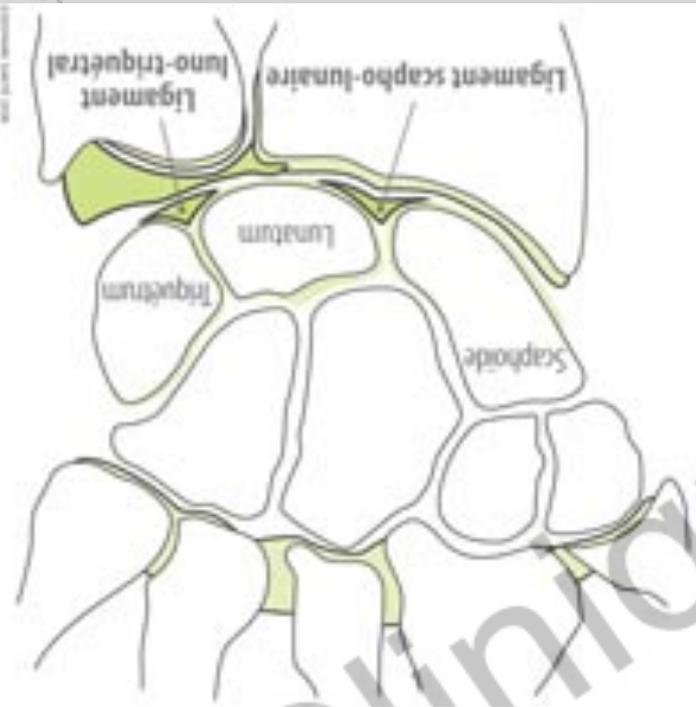

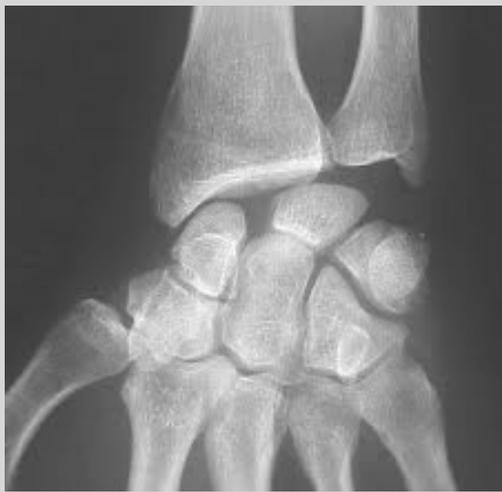

# Vissage percutané / arthroscopie ?



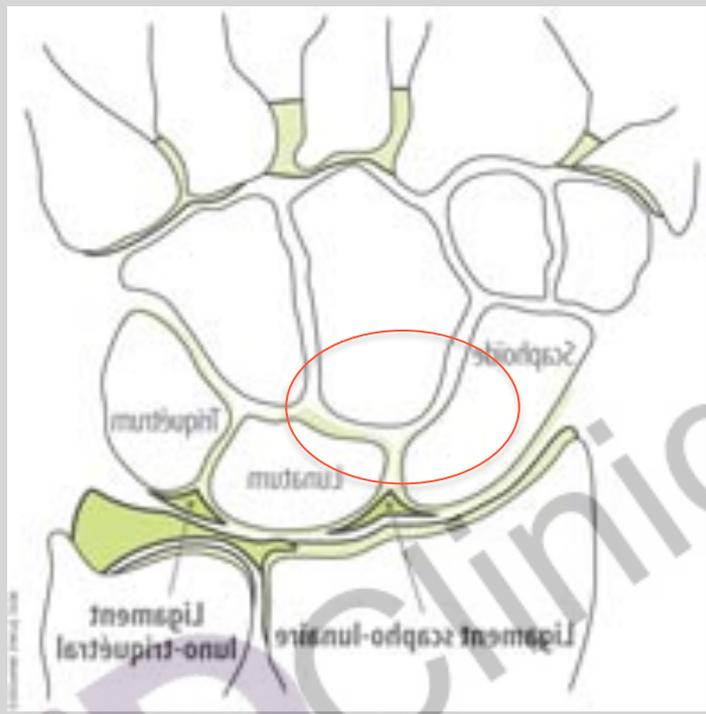

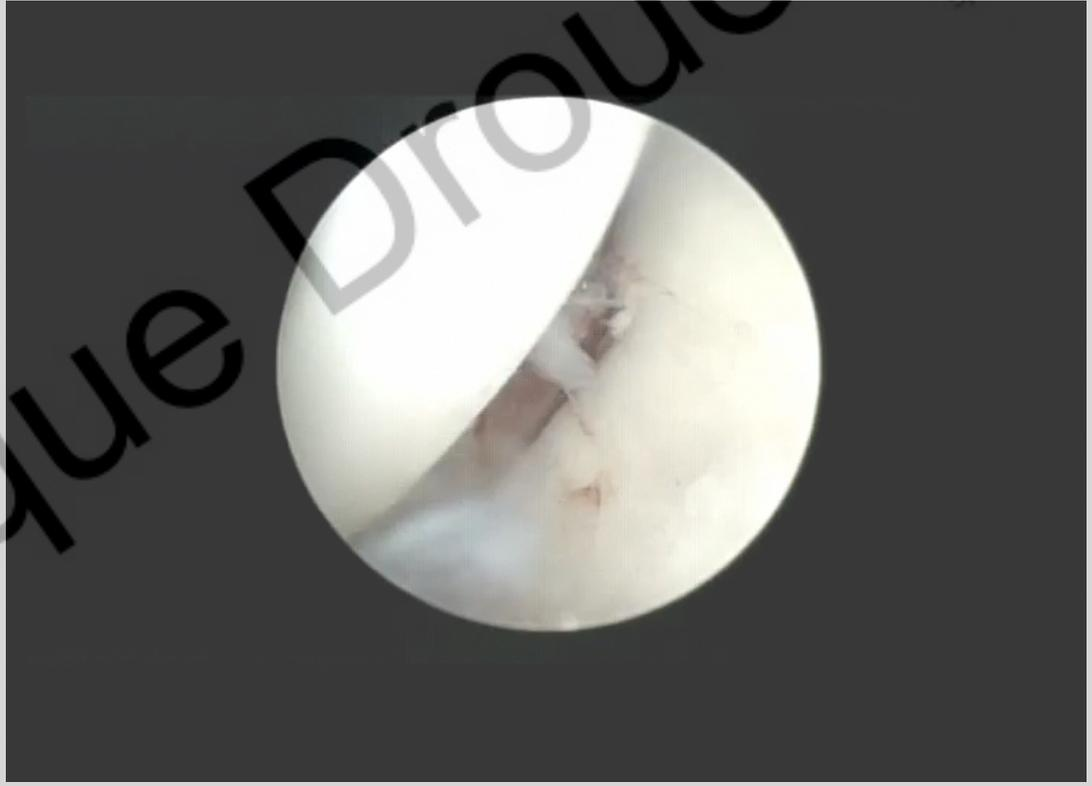

# Vissage percutané / arthroscopie ?







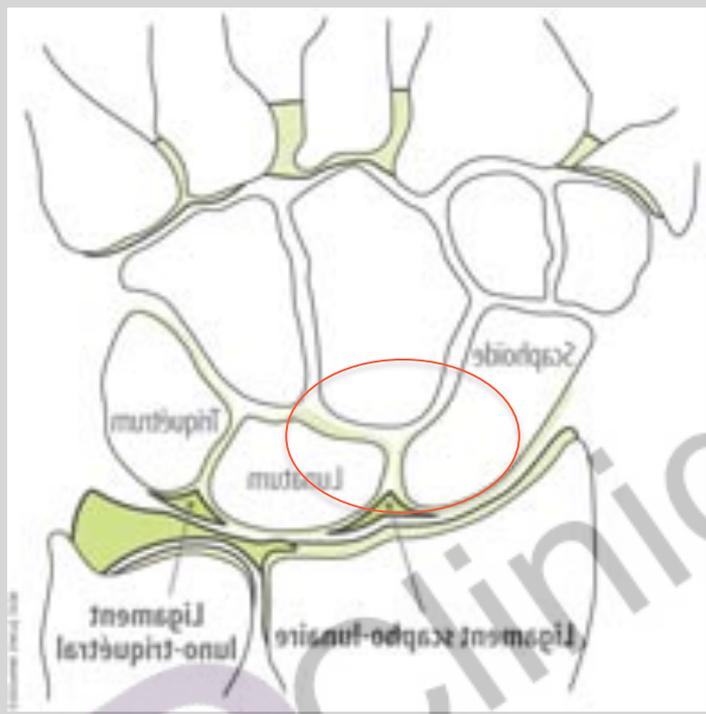

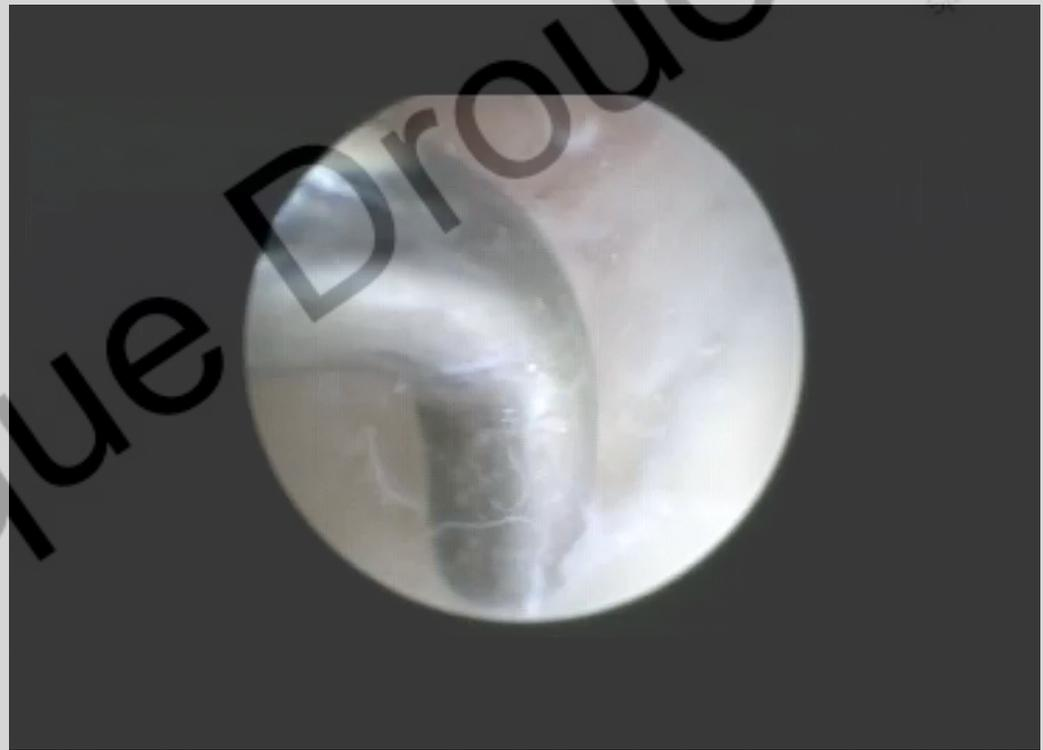

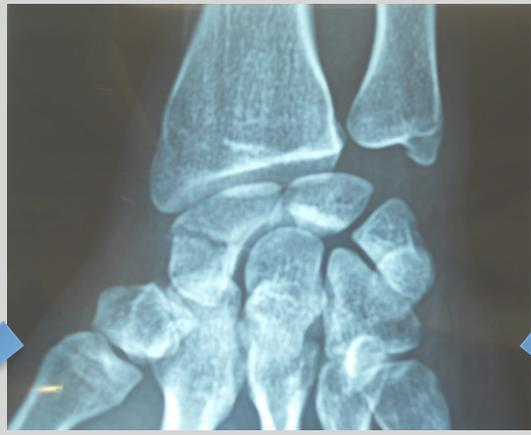

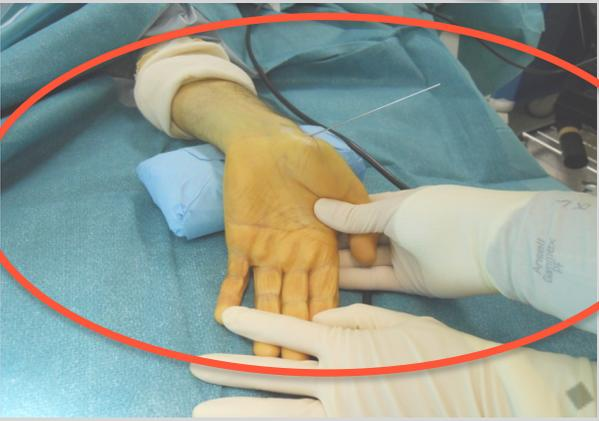

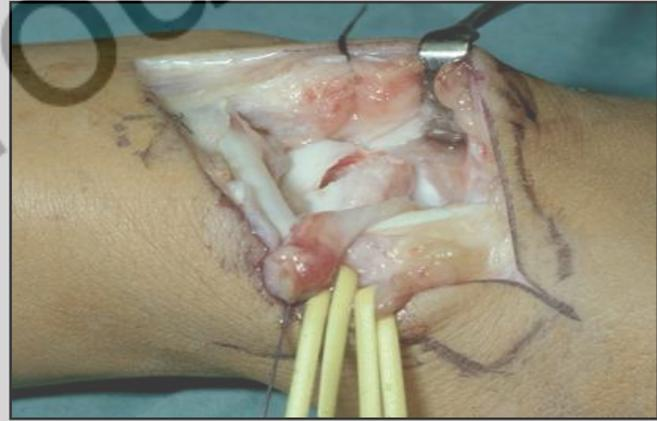

Réduction impossible



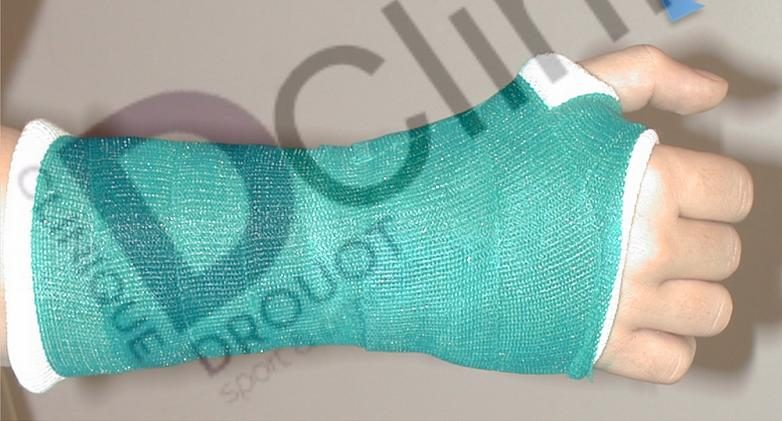

Choix du patient  
Fracture incomplète

# TAKE HOME MESSAGE

## 1/ Fracture du radius (Age , activité, fracture)

- Plaque Antérieure ++
- Brochage
- Traitement orthopédique

## 2/ Fracture du scaphoïde (Age, activité, fracture)

- Vissage percutané +++
- Chirurgie à ciel ouvert
- Traitement orthopédique



Merci

